MI

Medisight Imaging & Diagnostics
Digital X-ray · Ultrasound · CT · MRI

Prabhat Road, Lane 7, Erandwane, Pune 411004
Tel: +91 20 2567 3300
imaging@medisight.example

X-RAY CHEST PA VIEW

Patient Name	**: Mr. Gurpreet Singh Bains**	Accession No.	: MI-XR-26-10053
Age / Sex	: 53 Y / Male	Modality	: Digital radiography (DR)
Patient ID	: LCM-10241	Study Date	: 05/10/2026
Referred By	: Dr. Ananya Rao	Reported	: 05/10/2026 01:30 PM

CLINICAL DETAILS

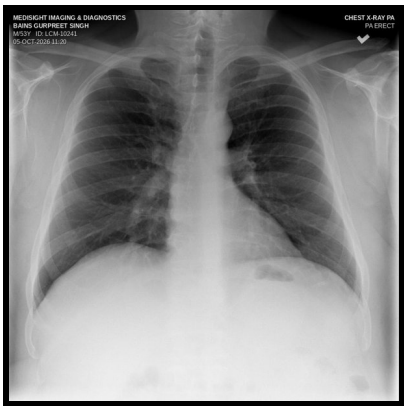
Exertional chest discomfort. Smoker.

FINDINGS

Lungs are clear. No consolidation or effusion. Cardiac size normal. Aortic knuckle normal. Bony thorax normal.

IMPRESSION

1. No significant abnormality.



Key image

Kindly correlate clinically. Not valid for medico-legal purposes.

Dr. Prasad Gokhale
MD (Radio-diagnosis), Consultant Radiologist